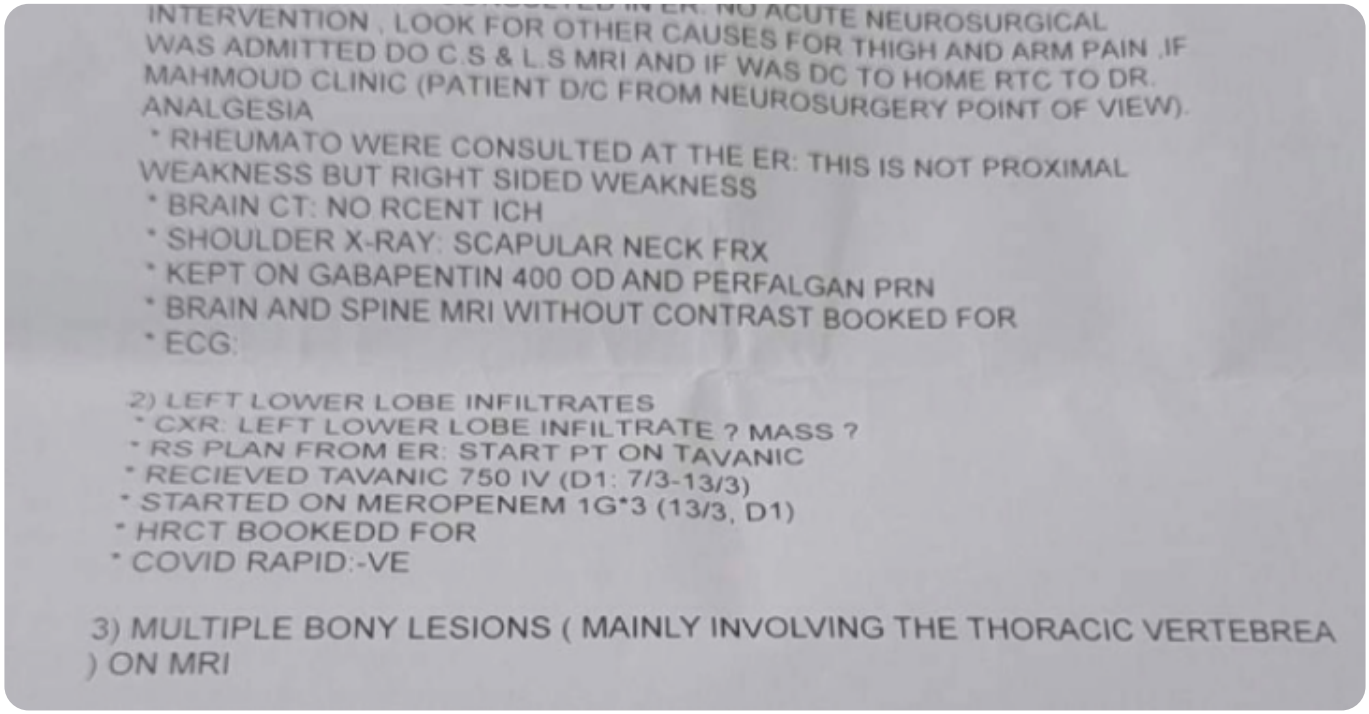

INTERVENTION , LOOK FOR OTHER CAUSES FOR THIGH AND ARM PAIN ,IF
WAS ADMITTED DO C.S & L.S MRI AND IF WAS DC TO HOME RTC TO DR.
MAHMOUD CLINIC (PATIENT D/C FROM NEUROSURGERY POINT OF VIEW).
ANALGESIA
* RHEUMATO WERE CONSULTED AT THE ER: THIS IS NOT PROXIMAL
WEAKNESS BUT RIGHT SIDED WEAKNESS
* BRAIN CT: NO RCENT ICH
* SHOULDER X-RAY: SCAPULAR NECK FRX
* KEPT ON GABAPENTIN 400 OD AND PERFALGAN PRN
* BRAIN AND SPINE MRI WITHOUT CONTRAST BOOKED FOR
* ECG:

2) LEFT LOWER LOBE INFILTRATES
* CXR: LEFT LOWER LOBE INFILTRATE ? MASS ?
* RS PLAN FROM ER: START PT ON TAVANIC
* RECIEVED TAVANIC 750 IV (D1: 7/3-13/3)
* STARTED ON MEROPENEM 1G*3 (13/3, D1)
* HRCT BOOKEDD FOR
* COVID RAPID:-VE

3) MULTIPLE BONY LESIONS (MAINLY INVOLVING THE THORACIC VERTEBREA
) ON MRI

Oma helpen genezen van uitgezaaide kanker

my grandmother. she has had uterine cancer and this has started to sow all over her body

Donate on the fundraising campaign

Scan and Donate

Point your phone's camera at the QR code.

Or go to

steunactie.be/en/-19457

Fundraiser organised by

Sh Khmayes