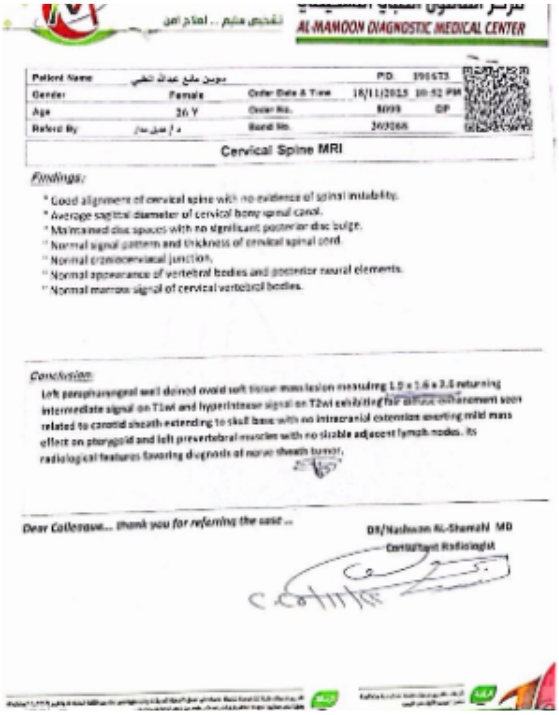


AL-MAMOON DIAGNOSTIC MEDICAL CENTER

Cervical Spine MRI

Findings:

* Good alignment of cervical spine with no evidence of spinal instability.
* Average sagittal diameter of cervical bony spinal canal.
* Maintained disc spaces with no significant posterior disc bulge.
* Normal signal pattern and thickness of cervical spinal cord.
* Normal craniocervical junction.
* Normal appearance of vertebral bodies and posterior neural elements.
* Normal marrow signal of cervical vertebral bodies.

Conclusion:

Dear Colleague... thank you for referring the case ...

help mijn tante als u kan

Noodhulp gevraagd – Tumoroperatie voor mijn tante (4.000€ nodig)

Doneer op de inzamelingsactie

Scan en Doneer

Richt de camera van je telefoon op de QR-code.

Of ga naar

steunactie.be/nl/-58797

Actie georganiseerd door

Fares hakim